



Rob Scott Millar and Ashley Chin Cardiac Clinic, University of Cape Town / Groote Schuur Hospital Cardiac Arrhythmia Society of Southern Africa (CASSA)



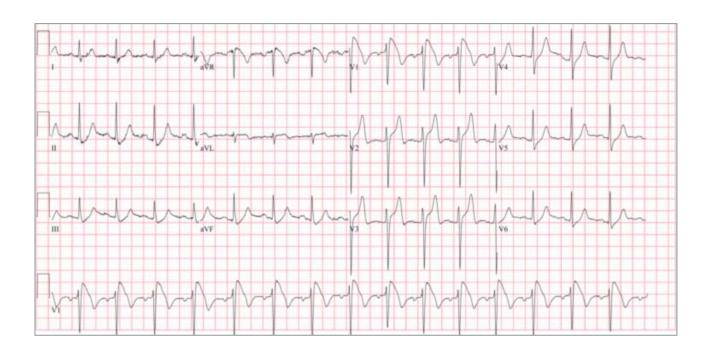

A 40-year-old male patient presents to the clinic with non-specific palpitations.

QUESTION: What is the ECG diagnosis?

- a. Right bundle branch block (RBBB) with an acute anterior/septal ST elevation myocardial infarction (STEMI).
- b. Normal variant of ST segment elevation ("male pattern").
- c. Diffuse subendocardial ischaemic pattern.
- d. Epsilon wave.
- e. Brugada pattern.

Please analyse the ECG carefully and commit yourself to an answer before checking the explanation.

ANSWER on page 52