



Rob Scott Millar and Ashley Chin

Cardiac Clinic, University of Cape Town / Groote Schuur Hospital Cardiac Arrhythmia Society of Southern Africa (CASSA)

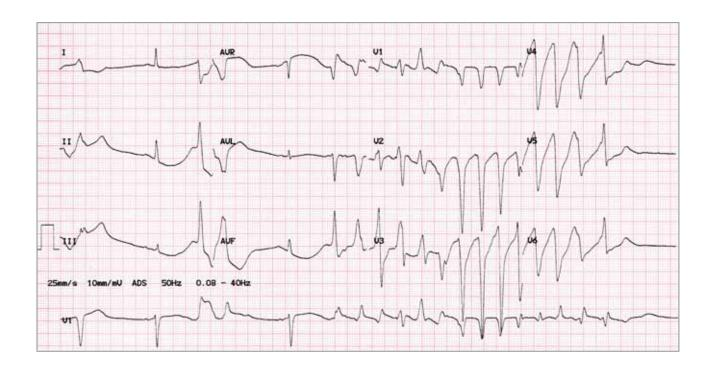

ECG recorded from a 64-year-old woman, admitted after a number of seizures during which time no pulse was palpable. In between episodes, she was lucid with a BP of 160/90mmHg.

Which ONE of the following is the best ECG diagnosis?

- a. Polymorphic ventricular tachycardia
- b. Movement artefact due to seizure
- c. Torsades de pointes
- d. Pre-excited atrial fibrillation

Please analyse the ECG carefully and commit yourself to an answer before checking the explanation.

ANSWER on page 96