MOLECULAR IMAGING

Molecular Imaging of Cardiovascular Disease

Authors: J. Verjans, L. Hofstra

Department of Cardiology, Cardiovascular Research Institute Maastricht, University Maastricht.

Address for correspondence:

Leo Hofstra, MD PhD Associate professor, Department of Cardiology P. Debyelaan 25 6229 HX Maastricht The Netherlands

Email:

l.hofstra@cardio.unimaas.nl

ABSTRACT The ability to visualize morphology and function of the heart plays a central role in cardiology practice today. However, clinical tools to diagnose processes in an early phase on a molecular level in order to prevent dysmorphy or dysfunction are still lacking. There is a need for early diagnosis of molecular processes on a pre-disease level and the ability to monitor existing and novel treatments enabling personalized medicine. Molecular imaging is emerging in research and early clinical trials as a very promising approach in diagnosis and monitoring of heart disease. In this review we aim to discuss the potential of molecular imaging in cardiovascular disease.

INTRODUCTION

Ischemic heart disease and cerebrovascular disease are the leading causes of death and account for about 43% and 33%, of all 16,7 million cardiovascular deaths worldwide, respectively. Of the 20 million survivors of heart attacks and strokes, a significant proportion requires costly care⁽¹⁾. In anticipation of this increase in costs, there is an ongoing shift from treatment towards early detection and even prevention of cardiovascular pathology. Individual variability in response to disease or treatment stresses the need for imaging tools which are capable of early detection and therapy monitoring. Molecular imaging is emerging as one of the technologies that will be able to fulfil these needs^(2, 3).

Here we review the concept and potential of molecular imaging in the cardiology clinic. This will be illustrated by examples of promising technologies in imaging of cell death in the heart and atherosclerosis that have entered the clinical trial stage.

THE CONCEPT OF MOLECULAR IMAGING

Molecular imaging can be defined as the in vivo characterization and measurement of biological processes at the cellular and molecular level within living organisms⁽⁴⁾. It has recently been observed with increased interest in cardiovascular disease, as conventional imaging is effective, but lacks the capability of diagnosis of the early stage of pathologic processes. Molecular imaging technology has shown to have potential to visualize processes in a pre-disease stage and monitor early therapeutic effects (Figure 1). Finally, if imaging technology could be capable of visualizing the efficacy of existing therapeutics and novel ones such as gene delivery, this could represent a great advance in personalized treatment of patients.

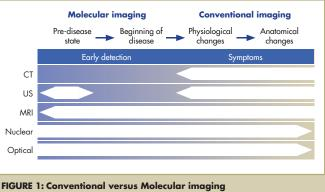

Molecular imaging requires a shift from imaging anatomical and physiological changes towards detection of molecular changes underlying the disease, with the ability to visualize processes in a pre-disease or beginning stage.

The development of molecular imaging tools is a challenging process. First, clinically relevant targets need to be found and analyzed to what extent they represent an ongoing disease-related cellular or molecular process of interest. Subsequently, a suitable probe needs to be developed, along with an appropriate tracer for in vivo application, using efficient organ and intracellular targeting and amplification strategies. Finally, evaluation of the probe in vitro and in vivo is necessary before it can be advanced into clinical trials. In Figure 2 the development of molecular imaging tools is explained in more detail.

Some of these targets have been identified for imaging of molecular and cellular processes that reflect important pathophysiological processes in cardiovascular disease. Several interesting targets have been clinically tested in atherosclerosis, in particular detection of the plaque that is vulnerable to rupture⁽⁵⁾, and imaging of thrombi⁽⁶⁾. Furthermore, cell death has been visualized in patients with myocardial infarction,^(7,8) heart failure⁽⁹⁾ and also in oncology,^(10,11) another important field for molecular imaging. The main modalities that are being used for molecular imaging in cardiovascular disease are PET (positron emission tomography) and SPECT (single photon emission computed tomography), magnetic resonance (MR), ultrasound (US) and near-infrared fluorescence (NIRF). Most of these tools are used preclinically; however, some have managed to embark in the clinical setting.

Nuclear medicine has the longest history of molecular imaging, with first specific targets being imaged over 30 years ago. It consists of molecular probes, labelled with a short-lived positron- or gamma (photon) emitting radionuclide, which are injected into the human body. Subsequently, its distribution is analyzed with PET or SPECT to understand the interaction between the radiolabeled molecular probe and its target molecules in vivo⁽¹²⁾. Currently, the most widely used PET radiopharmaceutical is the glucose analog ¹⁸F-FDG (fluoro-2-deoxy-Dglucose). ¹⁸F-FDG has been used extensively to estimate glucose utilization in heart and brain. ¹⁸F-FDG stays inside the cells, since ¹⁸F-FDG lacks the 2-oxygen in glucose, disabling glycolysis before radioactive decay. Therefore ¹⁸F-FDG gives a good reflection of the distribution of glucose uptake in the body, and allows for imaging cells with high metabolic rate. In general, PET facilities must have cyclotrons to make ultra-short half-lived radionuclides (F-18: 108 min, C-11: 20 min, N-13: 10 min, O-15: 2 min). Like PET, SPECT is a quantitative, radionuclide-based imaging method, although it is up to two orders of magnitude less sensitive than PET. It employs longer-lived radionuclides, often requiring chelation chemistry for appropriate linking to the targeting agent. The most common gamma emitters used are technetium-99m, iodine-123, indium-111, and iodine-131 with physical half-lives of 6 hrs, 13 hrs, 3 days and 8 days, respectively.

Another good candidate for molecular imaging is magnetic resonance imaging (MRI)⁽¹³⁾. Although the sensitivity is relatively low when compared with PET or SPECT, MRI allows high-resolution anatomical and functional images of the cardiovascular system. The detection of events at the molecular level, however, usually requires high sensitivity. In response to the inadequate sensitivity of gadolinium chelates, novel MR contrast agents have been developed with significantly higher relaxivities⁽¹⁴⁾. These include paramagnetic gadolinium-containing liposomes and superparamagnetic iron oxide nanoparticles⁽¹⁵⁾.

Also in the field of ultrasound, targeted microbubbles or other acoustically active nanoparticles are being used for molecular imaging^(16, 17). Microbubbles are injected and targeted to the diseased tissue where they produce a detectable acoustic signal. Targeting of the bubbles is achieved by conjugating ligands to the microbubble surface. As the size of microbubbles is relatively large (1-2 μ m), these contrast agents cannot leave the intravascular space,⁽¹⁷⁾ unless the vasculature in the target organ becomes leaky⁽¹⁸⁾. Consequently, molecular imaging of contrast ultrasound has involved mainly molecular changes within the vascular compartment. Targeted contrast ultrasound has therefore been applied in angiogenesis,^(19, 20) vascular inflammation^(21, 22) and thrombus formation⁽²³⁾.

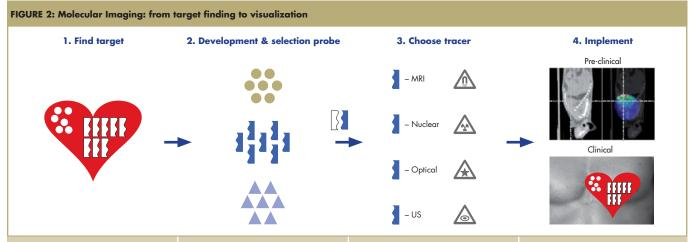

Defining a problem: In developing a clinical molecular imaging tool, a clinical problem must be defined that is relevant (e.g. atherosclerosis) and is represented by an ongoing cellular or molecular process (e.g. plaque inflammation). Target finding techniques and subsequent selection are essential elements in this process. In addition, the target has to follow certain requirements, such as the abundance of binding sites (e.g. macrophages) in the (patho)physiologic process, and minimal uptake in adjacent tissues. Selection and development of a targeting probe: one must design/ find or produce a probe, for example a peptide or a protein, which binds the target of interest. The probe's biodistribution is of critical importance. Ideally, the probe should be excreted by the body in a way that maximizes circulation and targeting time. However, clearance of the probe should be rapid enough to allow for sufficient contrast between the target tissue (e.g. the vulnerable plaque) and the blood pool. Selecting a sensitive and clinically applicable tracer: In order to visualize a targeting probe, it needs to be linked to a contrast agent or tracer. A whole range of contrast agents and tracers has been developed, the most promising being radioisotopes for SPECT or PET, paramagnetic particles for MR, microspheres for US or fluorescent optical probes for NIRF. Implementation of the molecular imaging tool: After in vitro validation, in vivo studies need to be performed to validate the use of the novel molecular imaging probe in preclinical models of disease. Visualization, correlation of localization and extent of uptake to the ongoing cellular or molecular process is required, before clinical application can be considered.

MOLECULAR IMAGING OF CARDIOVASCULAR DISEASE

Finally, near infrared fluorescence (NIRF) has emerged as one of the most sensitive applications that is widely applied in small animal research. The main restriction of using NIRF is the limited penetration depth^(24, 25). Despite this limitation, NIRF imaging may become useful in the detection of superficial signal in tissues such as the breast and the carotid artery. In addition, a promising approach of NIRF is fiberoptical imaging to characterize vulnerable components of atheroma in the cath lab⁽²⁶⁾.

The abovementioned molecular imaging tools have been listed in an overview (Table I) to provide information on the spatial and temporal resolution, sensitivity, depth and dosing of each modality. The combination of molecular imaging tools with existing anatomical modalities, such as computed tomography (e.g. PET/SPECT-CT) and expected in the future, magnetic resonance imaging (e.g. PET-MR), enables localization of the uptake and improved quantification, specificity and sensitivity.

TABLE I: Characteristics of imaging modalities					
Modality	Spatial resolution	Depth	Temporal resolution	Sensitivity (mol/L)	[Molecular probe]
CT	50–200 µm	No limit	min	-	N/A
Ultrasound	50–500 µm	mm-cm	sec-min	-	µg-mg
MRI	25–100 µm	No limit	min-hrs	10-3-10-5	µg-mg
Nuclear					
PET	I–2 mm	No limit	10 s-min	10-11-10-12	ng
SPECT	0.5–1.5 mm	No limit	min	10-10-10-11	ng
Optical					
Bioluminescence	3–5 mm	I–2 mm	sec-min	10-15-10-17	µg-mg
Fluorescence	2–3 mm	<1 mm	sec-min	10 ⁻⁹ -10 ⁻¹²	µg-mg

CLINICAL MOLECULAR IMAGING IN CARDIOVASCULAR DISEASE

Imaging of cell death

Programmed cell death plays a crucial role in the pathogenesis of cardiovascular disease. A noninvasive imaging technique capable of localizing and quantifying cell death would permit assessment of disease progression or regression and similarly define the efficacy of therapy designed to inhibit or induce cell death. Necrosis and apoptosis are two distinct types of cell death which are hallmarks of injury after myocardial infarction^(27,28). Necrosis occurs after exogenous insults such as ischemic, or inflammatory injury, and manifests itself by cellular swelling and rupture, disintegration of subcellular organelles, and their release of factors to extracellular vicinity that incites inflammatory response⁽²⁷⁾. In contrast, apoptosis occurs by activation of a suicide program that leads to contractile protein fragmentation and condensation, along with DNA fragmentation and chromatin condensation; the cell shrinks and forms small apoptotic bodies, which are cleared without disruption of surrounding tissue architecture or induction of inflammation⁽²⁷⁾. It has been traditionally believed that ischemia is associated with necrotic cell death. Recently it has been demonstrated that ischemic cell damage initiates the cascade of the apoptotic cell death program, which is an

energy-requiring process in contrast to necrosis. As the energy production ceases in ischemia, a large proportion of the apoptotic cells die by the passive process of secondary necrosis.

Apoptosis leads to even redistribution of phospholipids across the lipid bilayer, with abundant expression of phosphatidylserine (PS) on the outer surface of the cell membrane^(29, 30). Annexin A5 (Anx A5), an endogenous human protein, has high affinity for exteriorized PS,^(31, 32) and has been employed for SPECT imaging following intravenous injection after labelling with technetium-99m. The first clinical use of technetium-99m labelled Annexin A5 has been to visualize cell death in patients with acute myocardial infarction⁽⁷⁾. In this study, the Anx A5 SPECT scan showed uptake that was clearly confined to the region of perfusion loss as demonstrated by ²⁰¹thallium perfusion imaging (see Figure 3A). Based on earlier studies in mice, the explanation of Anx A5 positivity in the myocardial region is likely to reflect the aggregate of cell death, both necrosis as well as apoptosis⁽⁷⁾.

In a recent study, Annexin A5 imaging has also been performed in 9 patients with non-ischemic cardiomyopathy and advanced heart failure⁽⁹⁾. Of the nine patients, five showed Annexin A5 uptake in the left ventricular myocardium, without uptake in the right ventricle (Figure 3B). Uptake was found in focal regions in the myocardium in three patients, whereas one patient showed diffuse cardiac uptake of the technetium-99m labeled Annexin. Myocardial perfusion was essentially normal in the patients and did not match the areas of Annexin A5 uptake, contrasting with the infarction perfusion defect and uptake. These four patients had dilated cardiomyopathy (DCM) and had recently experienced worsening of heart failure in the last 3 months. The fifth patient had a myosin gene mutation and demonstrated a positive, diffuse uptake explained by a substantial decrease in LVEF in the past 6 months. Imaging cell death in heart failure may be used to monitor and compare therapeutic interventions aimed at reducing the degree or rate of development of DCM.

The presence of cardiac masses poses a diagnostic problem, since biopsies are associated with a high complication rate. Malignant tumors are characterized by an increased mitotic cell count as well as the rate of apoptosis, as compared to benign tumors⁽³³⁾. In an early clinical report, SPECT imaging of an intracardiac sarcoma was performed in a patient using ^{99m}Tc-Anx A5 along with a thallium-201 perfusion scintigram⁽¹¹⁾. Molecular imaging using Anx A5 might therefore distinguish between benign and malignant lesions and could provide prognostic information noninvasively and determine the strategy in the individual patient.

Imaging the unstable atherosclerotic plaque

Most of the acute coronary syndromes are thought to be the result of thrombosis of the coronary $artery^{(34)}$. The etiology of thrombosis is three-fold: plaque rupture (55-60% of cases), erosion (30-35%) and

differentiate between benign and malignant

lesions and could help improve the treatment

strategy in the individual patient. (VLA=Vertical

FIGURE 3: Molecular imaging of cell death

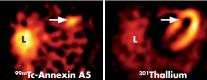

A: Myocardial infarction imaging - Acute anteroseptal infarction in patient visualized with ^{99m}Tc-labelled Anx A5. The image on the left shows increased ^{99m}Tc-Annexin-A5 uptake in the anteroseptal region 22 hours after reperfusion (L=liver uptake). The image on the right (perfusion scintigraphy 6–8 weeks after discharge) shows an irreversible perfusion defect which coincides with the area of increased ^{99m}Tc-Annexin-A5 uptake (arrow). Anx A5 positivity likely reflects the aggregate of cell death after myocardial infarction. Modified from original figure by Hofstra et al. Lancet 2004⁽⁷⁾.

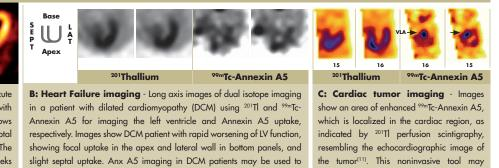

calcified nodules (3-7%)⁽³⁵⁻³⁸⁾. The ruptured plaque is characterized by a lesion with a necrotic core, with an overlying thin ruptured fibrous cap that results in obstruction of the coronary artery. The eroded plaque has a thrombus which adheres to a proteoglycan-rich layer and smooth muscle cells with minimal inflammation. Lastly, the calcified nodule is the least common of all lesions that cause thrombosis. It shows a calcified plate with superimposed bony nodules that result in discontinuity of the fibrous cap without endothelial cells with overlying luminal thrombus.

monitor the development of DCM.

The knowledge that a large fraction of ruptured plaques have nonsignificant stenoses warrant the move beyond stress testing and coronary angiography in order to attempt identification of high risk patients with potentially vulnerable plaques that are not flowlimiting^{(39-41)}. Multi-slice computed tomography (MSCT) is one of the important candidates for detection of atherosclerotic lesions in the coronary artery wall following an intravenous injection of a contrast agent⁽⁴²⁾. MSCT technology has dramatically increased the ability to detect coronary artery plaque noninvasively in patients at risk, detecting both soft and calcified plaques for imaging. However, the ability to identify the biological characteristic of high risk plaques using MSCT remains limited. Therefore, the challenge remains to find a method that detects the potentially lethal plaque. To achieve this, quantifiable information regarding the cellular, biochemical and molecular composition of lesions needs to be obtained. Various imaging techniques, such as angioscopy⁽⁴³⁾ and intravascular ultrasonography^(44, 45) or more recently with optical coherence tomography,^(46, 47) thermography,^(48, 49) elastography^(50, 51) and magnetic resonance imaging,⁽⁵²⁾ have attempted to characterize these plaques using tissue characteristics such as fibrous cap thickness, necrotic core and the severity of the inflammatory component in the lesions. Although promising, these technologies have shown limited clinical success.

To collect information about the molecular and cellular composition of plaques, PET and SPECT nuclear imaging have emerged as potential tools to find a plaque vulnerable to rupture. Potential targets for the detection of inflammation in vulnerable plaque are LDL and macrophage content⁽⁵³⁾. Although the application of nuclear imaging to characterize atherosclerotic lesions is still in its infancy, one of the first promising attempts was imaging the unstable plaque using ^{99m}Tc-Anx A5⁽⁵⁴⁾. In a preliminary study, 4 patients were imaged with carotid vascular disease, 2 of whom had suffered a recent transient ischemic attack (TIA). Anx A5 uptake was seen in the carotid region in the two patients, with recent TIA. No uptake was discernable in the other two patients who were being treated with statins after suffering a TIA longer than six months prior to imaging (Figure 4A). One day after Anx A5 SPECT imaging, patients underwent carotid endarterectomy. Positive images correlated with plaque macrophage content and Anx A5 uptake, whereas both patients with negative annexin scans had smooth muscle cell-rich lesions. One of the two positive patients with recent TIA had a large atheroma in the contralateral carotid artery, however without Anx A5 uptake. These data indicate a promising potential for Anx A5 imaging for the detection of the vulnerable plaque.

Long Axis)

The first studies to show that ¹⁸F-FDG might have a role in imaging atherosclerosis were performed in a rabbit model, showing uptake by macrophages in plaques in the aortic arch. ¹⁸F-FDG uptake appeared to be related to macrophage content of the plaque⁽⁵⁵⁾. Consequently, a clinical study using FDG-PET imaging was performed by Rudd et al.⁽⁵⁶⁾, where FDG-PET scans were performed on 8 patients who had suffered a recent TIA and in whom there was evidence of internal carotid artery stenosis. Co-registration with CT angiograms confirmed significant FDG uptake coinciding with identified stenotic plaques. In the contralateral asymptomatic plaques, significantly less FDG uptake was found (p=0.005) and normal arteries did not show any uptake (Figure 4B).

MOLECULAR IMAGING OF CARDIOVASCULAR DISEASE

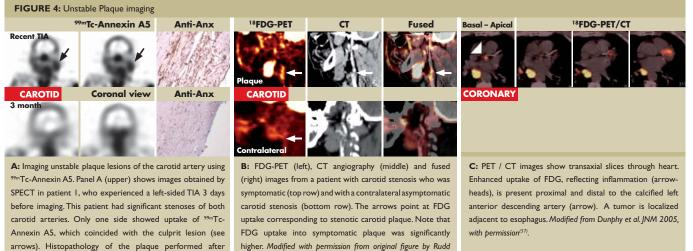

et al. Circulation 2002(56).

A: Imaging unstable plaque lesions of the carotid artery using ^{99m}Tc-Annexin AS. Panel A (upper) shows images obtained by SPECT in patient I, who experienced a left-sided TIA 3 days before imaging. This patient had significant stenoses of both carotid arteries. Only one side showed uptake of ^{99m}Tc-Annexin AS, which coincided with the culprit lesion (see arrows). Histopathology of the plaque performed after endarterectomy showed substantial infiltration of macrophages into the neointima, with extensive binding of annexin AS (anti-Annexin AS antibody, brown). Lower panel shows Anx AS imaging in a second patient, who had experienced a rightsided TIA three months before, did not show uptake in the carotid region, neither left or right. Histologic analysis showed a lesion rich in smooth-muscle cells, with negligible binding of Annexin AS. This preliminary study suggests that Anx AS may provide a valuable tool in assessing plaque vulnerability. *Modified from original figure by Kietselaer et al.* NEJM 2004⁽⁵⁴⁾.

In another study by Dunphy et al. patients with suspected cancer were scanned by CT and FDG-PET (Figure 4C)⁽⁵⁷⁾. Atherosclerotic coronary arteries were found in a subset of these patients. FDG uptake was found in the coronary artery with a proximal and multifocal pattern, which agreed with autopsy findings. One limitation of coronary ¹⁸F-FDG imaging was reflected by the fact that myocardial and hepatic FDG uptake prevented evaluation in coronary arteries in approximately half of the patients. The use of beta-blockers prior to imaging may be necessary to suppress this uptake in the myocardium.

The abovementioned glucose metabolism imaging studies provide proof of the principle that FDG-PET can image atherosclerotic plaque inflammation and is able to quantify plaque inflammatory cell activity. If confirmed, these observations suggest that FDG-PET could be used to identify potentially unstable plaques and to monitor effects of drug therapy on plaque inflammation.

OUTLOOK

Almost one-third of total global deaths are caused by the various forms of cardiovascular disease. Around 80% of these deaths take place in low and middle-income countries. Consequently, cardiovascular disease is estimated to be the leading cause of death in developing countries by 2010. Until recently, the diagnosis of cardiovascular disease has been principally focused on the early detection of anatomical and mechanical changes. However, molecular imaging techniques have advanced to the detection of early and pre-disease molecular and cellular changes and may prove useful for early diagnosis in such a way that events can be reduced or disease can even be prevented.

Another opportunity for molecular imaging lies in clinical trials for the evaluation of new drugs. By using a molecular imaging approach, a reduction in the number of patients is needed for a trial, since molecular imaging could be able to identify a high-risk subgroup in which most events would be expected to occur.

REFERENCES:

- Mathers CD SC, MaFat D, Rao C, Inoue M, Bernard C, et al. Global Burden of Disease 2000:Version 2. Methods and results. . Geneva:World Health Organization; 2002.
- Jaffer FA, Weissleder R. Molecular imaging in the clinical arena. Jama. Feb 16 2005; 293(7):855-862.
- Jaffer FA, Weissleder R. Seeing within: molecular imaging of the cardiovascular system. Circulation research. Mar 5 2004;94(4):433-445.
- Massoud TF, Gambhir SS. Molecular imaging in living subjects: seeing fundamental biological processes in a new light. Genes & development. Mar I 2003;17(5):545-580.
- Choi SH, Chae A, Chen CH, et al. Emerging approaches for imaging vulnerable plaques in patients. Curr Opin Biotechnol. Jan 16 2007.
- Choudhury RP, Fuster V, Fayad ZA. Molecular, cellular and functional imaging of atherothrombosis. Nature reviews. Nov 2004;3(11):913-925.
- Hofstra L, Liem IH, Dumont EA, et al. Visualisation of cell death in vivo in patients with acute myocardial infarction. Lancet. Jul 15 2000;356(9225):209-212.
- Jaffer FA, Sosnovik DE, Nahrendorf M, et al. Molecular imaging of myocardial infarction. Journal of molecular and cellular cardiology. Dec 2006;41(6):921-933.
- Kietselaer B, Reutelingsperger C, Boersma H, et al. Non-invasive Detection of Programmed Cell Death in Heart Failure using 99mTc-labeled Annexin A5 AHA. New Orleans; 2004.
- Sullivan DC. Molecular imaging in oncology. Ann Oncol. Sep 2006;17 Suppl 10:x287x292.
- 11. Hofstra L, Dumont EA, Thimister PW, et al. In vivo detection of apoptosis in an intracardiac tumor. Jama. Apr 11 2001;285(14):1841-1842.
- Dobrucki LW, Sinusas AJ. Molecular imaging. A new approach to nuclear cardiology. Q J Nucl Med Mol Imaging. Mar 2005;49(1):106-115.
- Winter PM, Caruthers SD, Wickline SA, et al. Molecular imaging by MRI. Current cardiology reports. Feb 2006;8(1):65-69.
- Sosnovik D, Weissleder R. Magnetic resonance and fluorescence based molecular imaging technologies. Progress in drug research. Fortschritte der Arzneimittelforschung. 2005;62:83-115.
- Lanza GM, Winter PM, Caruthers SD, et al. Magnetic resonance molecular imaging with nanoparticles. J Nucl Cardiol. Nov-Dec 2004;11(6):733-743.
- Kaufmann BA, Lindner JR. Molecular imaging with targeted contrast ultrasound. Curr Opin Biotechnol. Jan 20 2007.
- Lindner JR. Microbubbles in medical imaging: current applications and future directions. Nature reviews. Jun 2004;3(6):527-532.
- Oeffinger BE, Wheatley MA. Development and characterization of a nano-scale contrast agent. Ultrasonics. Apr 2004;42(1-9):343-347.
- Ellegala DB, Leong-Poi H, Carpenter JE, et al. Imaging tumor angiogenesis with contrast ultrasound and microbubbles targeted to alpha(v)beta3. Circulation. Jul 22 2003;108(3):336-341.
- Leong-Poi H, Christiansen J, Klibanov AL, et al. Noninvasive assessment of angiogenesis by ultrasound and microbubbles targeted to alpha(v)-integrins. Circulation. Jan 28 2003;107(3):455-460.
- Lindner JR, Song J, Christiansen J, et al. Ultrasound assessment of inflammation and renal tissue injury with microbubbles targeted to P-selectin. Circulation. Oct 23 2001;104(17):2107-2112.
- Lindner JR, Song J, Xu F, et al. Noninvasive ultrasound imaging of inflammation using microbubbles targeted to activated leukocytes. Circulation. Nov 28 2000;102(22): 2745-2750.
- Hamilton A, Huang SL, Warnick D, et al. Left ventricular thrombus enhancement after intravenous injection of echogenic immunoliposomes: studies in a new experimental model. Circulation. Jun 11 2002;105(23):2772-2778.
- 24. Weissleder R, Ntziachristos V. Shedding light onto live molecular targets. Nat Med. Jan 2003;9(1):123-128.
- Ntziachristos V, Ripoll J, Wang LV, et al. Looking and listening to light: the evolution of whole-body photonic imaging. Nature biotechnology. Mar 2005;23(3):313-320.
- Pande AN, Kohler RH, Aikawa E, et al. Detection of macrophage activity in atherosclerosis in vivo using multichannel, high-resolution laser scanning fluorescence microscopy. Journal of biomedical optics. Mar-Apr 2006;11(2):021009.
- Cellular pathology I: Cell injury and cell death. In: Cotran RS, Kumar V, Collins T, eds. Robbins Pathologic Basis of Disease. Philadelphia: Saunders; 1999.
- Narula J, Baliga R. What's in a name? Would that which we call death by any other name be less tragic? Ann Thorac Surg. Nov 2001;72(5):1454-1456.
- Zwaal RF, Schroit AJ. Pathophysiologic implications of membrane phospholipid asymmetry in blood cells. Blood. Feb 15 1997;89(4):1121-1132.
- Martin SJ, Reutelingsperger CP, McGahon AJ, et al. Early redistribution of plasma membrane phosphatidylserine is a general feature of apoptosis regardless of the initiating stimulus: inhibition by overexpression of Bcl-2 and Abl. J Exp Med. Nov I 1995;182(5):1545-1556.
- Van Engeland M, Nieland LJ, Ramaekers FC, et al. Annexin V-affinity assay: a review on an apoptosis detection system based on phosphatidylserine exposure. Cytometry. Jan 1 1998;31(1):1-9.

- Blankenberg FG, Katsikis PD, Tait JF, et al. In vivo detection and imaging of phosphatidylserine expression during programmed cell death. Proc Natl Acad Sci U S A. May 26 1998;95(11):6349-6354.
- 33. Naresh KN, Lakshminarayanan K, Pai SA, et al. Apoptosis index is a predictor of metastatic phenotype in patients with early stage squamous carcinoma of the tongue: a hypothesis to support this paradoxical association. Cancer: Feb 1 2001;91(3):578-584.
- 34. Falk E, Shah PK, Fuster V. Coronary plaque disruption. Circulation. Aug 1 1995;92(3): 657-671.
- Burke AP, Farb A, Malcom GT, et al. Coronary risk factors and plaque morphology in men with coronary disease who died suddenly. N Engl J Med. May 1 1997;336(18): 1276-1282.
- Kolodgie FD, Burke AP, Farb A, et al. The thin-cap fibroatheroma: a type of vulnerable plaque: the major precursor lesion to acute coronary syndromes. Curr Opin Cardiol. Sep 2001;16(5):285-292.
- Farb A, Tang AL, Burke AP, et al. Sudden coronary death. Frequency of active coronary lesions, inactive coronary lesions, and myocardial infarction. Circulation. 1995;92(7): 1701-1709.
- Virmani R, Kolodgie FD, Burke AP, et al. Lessons from sudden coronary death: a comprehensive morphological classification scheme for atherosclerotic lesions. Arterioscler Thromb Vasc Biol. 2000;20(5):1262-1275.
- Fayad ZA, Fuster V. Clinical imaging of the high-risk or vulnerable atherosclerotic plaque. Circ Res. Aug 17 2001;89(4):305-316.
- Muller JE, Abela GS, Nesto RW, et al. Triggers, acute risk factors and vulnerable plaques: the lexicon of a new frontier. J Am Coll Cardiol. Mar 1 1994;23(3):809-813.
- Johnson LL, Schofield L, Donahay T, et al. 99mTc-Annexin V Imaging for In Vivo Detection of Atherosclerotic Lesions in Porcine Coronary Arteries. J Nucl Med. July 1, 2005 2005;46(7):1186-1193.
- Inoue F, Sato Y, Matsumoto N, et al. Evaluation of plaque texture by means of multislice computed tomography in patients with acute coronary syndrome and stable angina. Circ J. Sep 2004;68(9):840-844.
- Mizuno K, Satomura K, Miyamoto A, et al. Angioscopic evaluation of coronary-artery thrombi in acute coronary syndromes. N Engl J Med. Jan 30 1992;326(5):287-291.
- Waller BF, Pinkerton CA, Slack JD. Intravascular ultrasound: a histological study of vessels during life. The new 'gold standard' for vascular imaging. Circulation. Jun 1992;85(6): 2305-2310.
- 45. Hodgson JM, Reddy KG, Suneja R, et al. Intracoronary ultrasound imaging: correlation of plaque morphology with angiography, clinical syndrome and procedural results in patients undergoing coronary angioplasty. J Am Coll Cardiol. Jan 1993;21(1):35-44.
- Yabushita H, Bouma BE, Houser SL, et al. Characterization of human atherosclerosis by optical coherence tomography. Circulation. Sep 24 2002;106(13):1640-1645.
- Brezinski ME, Tearney GJ, Weissman NJ, et al. Assessing atherosclerotic plaque morphology: comparison of optical coherence tomography and high frequency intravascular ultrasound. Heart. May 1997;77(5):397-403.
- Stefanadis C, Diamantopoulos L, Vlachopoulos C, et al. Thermal heterogeneity within human atherosclerotic coronary arteries detected in vivo: A new method of detection by application of a special thermography catheter. Circulation. Apr 20 1999;99(15): 1965-1971.
- Casscells W, Hathorn B, David M, et al. Thermal detection of cellular infiltrates in living atherosclerotic plaques: possible implications for plaque rupture and thrombosis. Lancet. May 25 1996;347(9013):1447-1451.
- De Korte CL, Pasterkamp G, Van der Steen AF, et al. Characterization of plaque components with intravascular ultrasound elastography in human femoral and coronary arteries in vitro. Circulation. Aug 8 2000;102(6):617-623.
- De Korte CL, Carlier SG, Mastik F, et al. Morphological and mechanical information of coronary arteries obtained with intravascular elastography; feasibility study in vivo. Eur Heart J. Mar 2002;23(5):405-413.
- Skinner MP,Yuan C, Mitsumori L, et al. Serial magnetic resonance imaging of experimental atherosclerosis detects lesion fine structure, progression and complications in vivo. Nat Med. Jan 1995;1(1):69-73.
- Davies JR, Rudd JH, Weissberg PL, et al. Radionuclide imaging for the detection of inflammation in vulnerable plaques. J Am Coll Cardiol. Apr 18 2006;47(8 Suppl):C57-68.
- Kietselaer B, Reutelingsperger C, Heidendal G, et al. Non-invasive detection of plaque instability using radiolabeled Annexin-V in patients with atherosclerotic carotid artery disease. N Eng J Med. 2004;350(14):1472-1473
- Vallabajosula S, Machac K, Knesaurek J. Imaging atherosclerotic macrophage density by positron emission tomography using F-18-flurodeoxyglucose (FDG). J Nucl Med. 1996;37:38p.
- Rudd JH, Warburton EA, Fryer TD, et al. Imaging atherosclerotic plaque inflammation with [18F]-fluorodeoxyglucose positron emission tomography. Circulation. Jun 11 2002;105(23):2708-2711.
- Dunphy MP, Freiman A, Larson SM, et al. Association of vascular 18F-FDG uptake with vascular calcification. J Nucl Med. Aug 2005;46(8):1278-1284.