



R. Scott Millar

Cardiac Clinic, University of Cape Town / Groote Schuur Hospital Cardiac Arrhythmia Society of Southern Africa (CASSA)



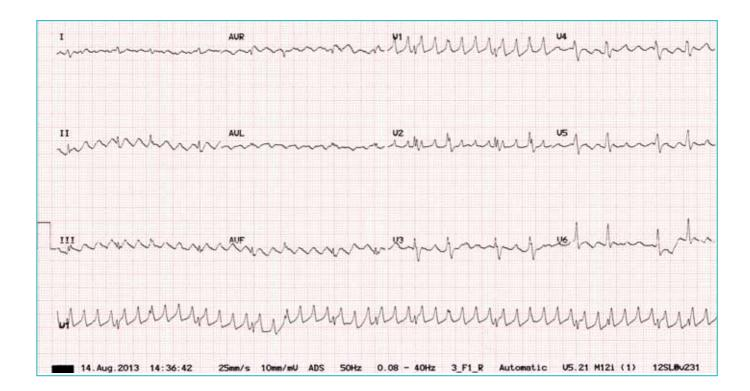

QUESTION: Which ONE of the following best describes this ECG:

- (a) Ventricular flutter
- (b) Parkinson's tremor
- (c) Atrial flutter with varying block
- (d) Ventricular fibrillation
- (e) AC interference

Please analyse the ECG carefully and commit yourself to an answer before checking the explanation.