



Rob Scott Millar and Ashley Chin

Cardiac Clinic, University of Cape Town / Groote Schuur Hospital Cardiac Arrhythmia Society of Southern Africa (CASSA)

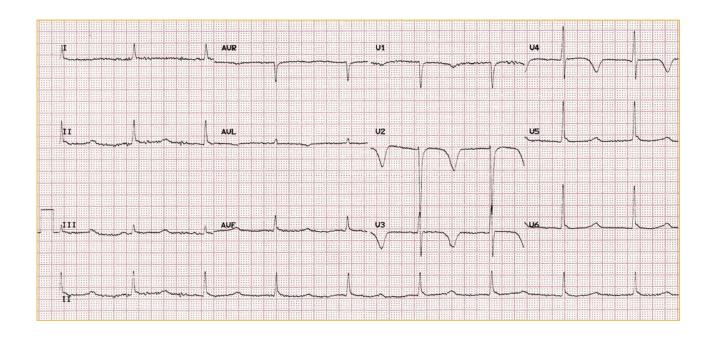

QUESTION 1: Which of the following diagnoses are compatible with this ECG:

- a. Wellens' Syndrome
- b. Acute intracranial pathology
- c. Class III antiarrhythmic drug
- d. Takotsubo cardiomyopathy
- e. All of the above.

QUESTION 2: Which of the following will be the most useful in elucidating the cause:

- a. Detailed history and physical examination
- b. Another ECG
- c. Stress ECG
- d. Coronary angiogram
- e. CT scan.

Please analyse the ECG carefully and commit yourself to an answer before checking the explanation.

ANSWER on page 92