## **Rob Scott Millar and Ashley Chin**

Cardiac Clinic, University of Cape Town/ Groote Schuur Hospital Cardiac Arrhythmia Society of Southern Africa (CASSA)

Rob Scott Millar ID: https://orcid.org/0000-0002-5608-0623
Ashley Chin ID: https://orcid.org/0000-0001-6930-3673
DOI: https://www.journals.ac.za/SAHJ/article/view/7588 / https://www.journals.ac.za/SAHJ/article/view/7589
Creative Commons License - CC BY-NC-ND 4.0



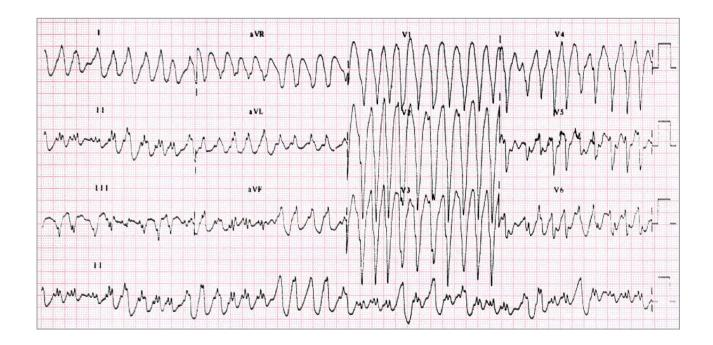

## QUESTION: Which ONE of the following is the best ECG diagnosis?

- a. Torsade de pointes
- b. Artefact
- c. Pre-excited atrial fibrillation
- d. Atrial fibrillation with left bundle branch block
- e. Polymorphic ventricular tachycardia
- f. Bidirectional ventricular tachycardia

Please analyse the ECG carefully and commit yourself to an answer before checking the explanation.

ANSWER on page 125