



**Rob Scott Millar and Ashley Chin** Cardiac Clinic, University of Cape Town/ Groote Schuur Hospital Cardiac Arrhythmia Society of Southern Africa (CASSA)

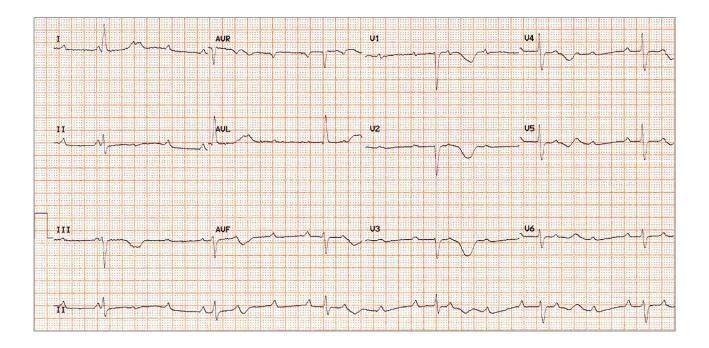

An 80-year-old woman complains of feeling very tired and short of breath on minimal exertion.

## QUESTION I: Which of the following diagnoses are compatible with this ECG?

- a. Complete heart block
- b. High grade AV block
- c. Mobitz II AV block
- d. Isorhythmic AV dissociation

## QUESTION 2: She is being monitored in ICU. Would you insert a temporary pacing lead?

- a. Yes
- b. No
- c. Maybe

Please analyse the ECG carefully and commit yourself to an answer before checking the explanation.

**ANSWER** on page 265