

Rob Scott Millar and Ashley Chin Cardiac Clinic, University of Cape Town/ Groote Schuur Hospital Cardiac Arrhythmia Society of Southern Africa (CASSA)

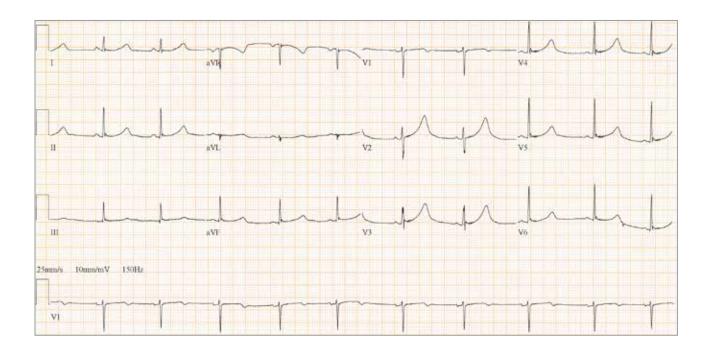

QUESTION I: Which of the following diagnoses are compatible with this ECG?

- a. Metabolic derangement
- b. Congenital Long QT Syndrome
- c. Subarachnoid haemorrhage
- d. Drug-induced QT prolongation
- e. All of the above

QUESTION 2: Which of the following will be the most useful in elucidating the cause?

- a. Detailed history and physical examination
- b. Another ECG
- c. Stress ECG
- d. CT scan

Please analyse the ECG carefully and commit yourself to an answer before checking the explanation.

ANSWER on page 133