## IMAGE IN CARDIOLOGY

# An unusual complication after mitral valve repair

#### Lorrita Kabwe, Hellmuth Weich and Alfonso Pecoraro

Division of Cardiology, Department of Medicine, Stellenbosch University and Tygerberg Hospital, Tygerberg, South Africa

### Address for correspondence:

Dr Alfonso Pecoraro
Division of Cardiology
Tygerberg Hospital
Francie van Zijl Avenue
Tygerberg
7505
South Africa

#### Fmail:

pecoraro@sun.ac.za

A 22-year-old lady presented to the outpatient department with new onset dyspnoea and effort intolerance. She had a prior history of successful mitral valve repair 5 years previously for symptomatic severe mitral regurgitation, secondary to myxomatous mitral valve prolapse. Clinical examination revealed an undisplaced apex with a parasternal heave (suggestive of right ventricular hypertrophy) and a soft ejection systolic murmur in the pulmonary area. On review of her previous echocardiograms, the pre-surgery apical 4 chamber (Figure IA) revealed a dilated left ventricle and atrium with normal right heart chambers. Her post-operative echocardiogram (Figure 1B) confirmed successful mitral valve repair with a reduction in left ventricular size and normal right ventricle. A review of her echocardiogram (Figure IC) at this visit, revealed new right ventricle dilatation with features of diastolic overload. No evidence of tricuspid/pulmonary incompetence was found. Transoesophageal echocardiography (Figure ID) confirmed a large atrial septal defect (ASD). We concluded that this was an iatrogenic ASD as a complication of mitral valve repair. The ASD was closed percutaneously with an amplatzer device (see online publication for video supplement).

latrogenic ASD after mitral valve surgery is a rare complication, with only a few cases described in the literature. (1,2) Comments

from the local surgeons were that if mitral valve repair was done via a transeptal incision, such a complication may occur if sutures break down. Successful percutaneous closure of such defects has been reported.<sup>(3,4)</sup>

Conflict of interest: none declared.

#### **REFERENCES**

- Timmis GC, Gordon S, Razvi SA. latrogenic atrial septal defect: An unusual complication of valvular heart surgery. American Heart Journal. 1972;83: 804-9.
- Khanna A, Barberena J, Skolnick D. An unusual case of shunting across the atrial septum after mitral valve repair. Journal of the American Society of Echocardiography. 2005:18:78-9.
- Pitcher A, Schrale RG, Mitchell AR, et al. Percutaneous closure of an iatrogenic atrial septal defect. Eur J Echocardiogr. 2008;9:294-5.
- Kadirogullari E, Aydın U, Şen O, et al. Closure of latrogenic atrial septal defect with percutaneous closure device or surgery: Which technique is safe? Vasc Med Surg. 2015,3:5 DOI: 10.4172/2329-6925.1000225.

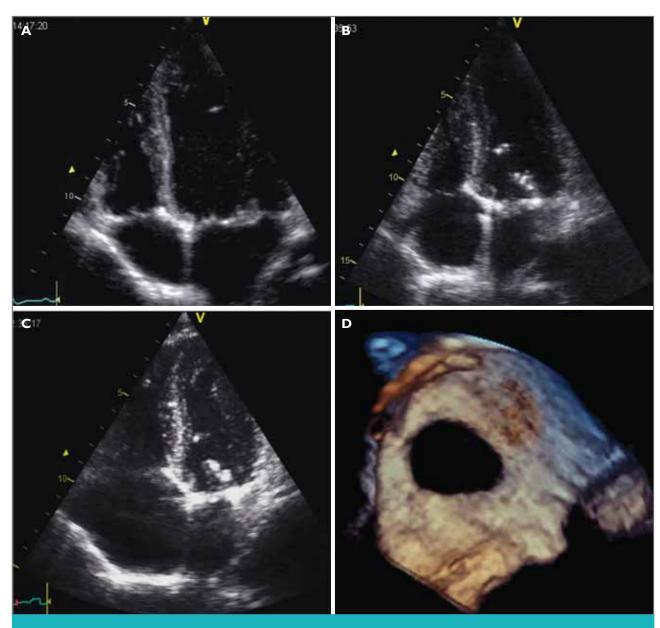

FIGURE 1A: Pre-operative apical 4 chamber showing a dilated left ventricle and left atrium due to severe MR.

1B: One day post mitral valve repair; apical 4 chamber view showing marked reduction in LV size.

1C: At presentation with iatrogenic ASD; apical 4 chamber view showing severe dilatation of both right atrium/ventricle and non dilated

 $\textbf{ID:} \ \textbf{3D} \ transoes ophagial \ view \ of \ intraatrial \ septum \ from \ the \ left \ atrial \ aspect, showing \ the \ ASD.$