## **Rob Scott Millar and Ashley Chin**

Cardiac Clinic, University of Cape Town / Groote Schuur Hospital Cardiac Arrhythmia Society of Southern Africa (CASSA)



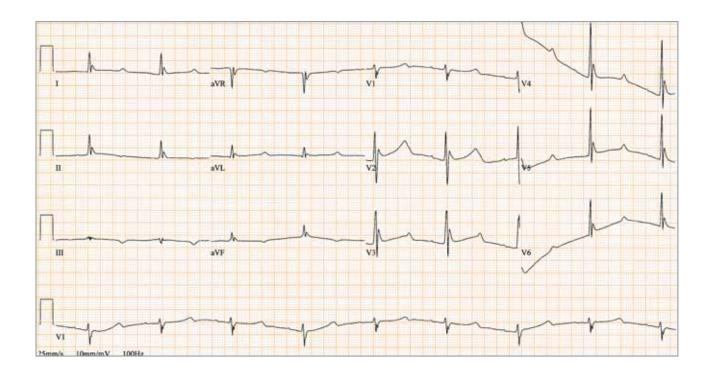

This 39-year-old man was found semiconscious in a doorway.

## QUESTION: Which ONE of the following is the best ECG diagnosis?

- a. Metabolic derangement
- b. Subarachnoid haemorrhage
- c. Sinus bradycardia with RBBB
- d. Long QT syndrome
- e. Type II Brugada syndrome
- f. Drug overdose

Please analyse the ECG carefully and commit yourself to an answer before checking the explanation.

ANSWER on page 50