ECG 4 |



Ashley Chin and Rob Scott Millar

Cardiac Clinic, University of Cape Town / Groote Schuur Hospital Cardiac Arrhythmia Society of Southern Africa (CASSA)



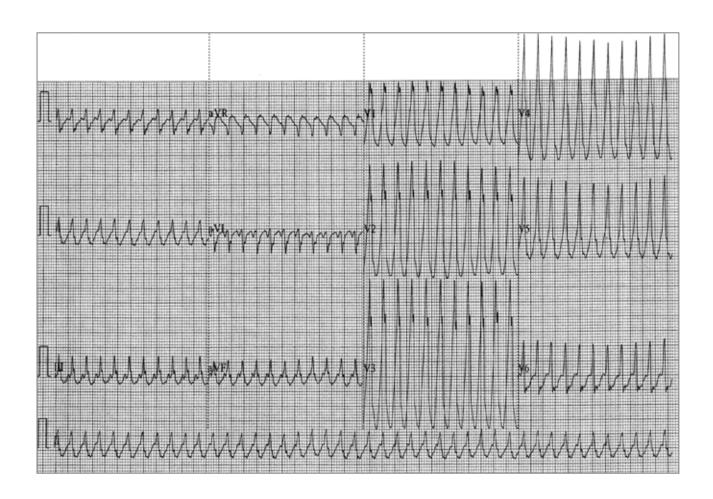

A patient presents to the emergency room with rapid palpitations.

QUESTION: Which ONE of the following is the best ECG diagnosis?

- a) Ventricular tachycardia
- b) SVT with RBBB
- c) Pacemaker tachycardia
- d) Pre-excited tachycardia
- e) a + d are possibilities

Please analyse the ECG carefully and commit yourself to an answer before checking the explanation.

ANSWER on page 38