



## **Rob Scott Millar and Ashley Chin**

Cardiac Clinic, University of Cape Town/ Groote Schuur Hospital Cardiac Arrhythmia Society of Southern Africa (CASSA)

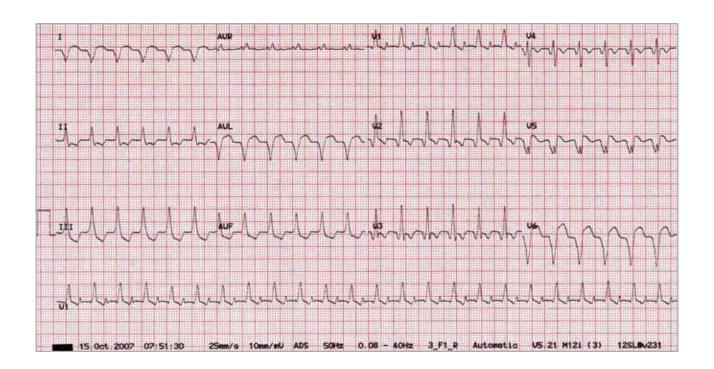

## QUESTION I: Which ONE of the following is the best ECG diagnosis?

- a. Ventricular tachycardia
- b. Supraventricular tachycardia with RBBB
- c. Pre-excited tachycardia (WPW)
- d. Supraventricular tachycardia with non-specific intraventricular conduction delay
- e. Pacemaker tachycardia

## QUESTION 2: Which of the following would assist with the diagnosis?

- a. IV adenosine
- b. A clinical history
- c. An ECG in sinus rhythm
- d. A vagal manoeuvre (carotid sinus massage or Valsalva)
- e. IV amiodarone

Please analyse the ECG carefully and commit yourself to an answer before checking the explanation.

ANSWER on page 254